



MORE CARE LESS COST

PAEDIATRICS DISEASE

Burning Cases-

Kids Cases - Burn



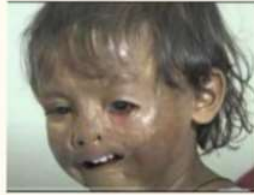

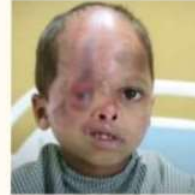

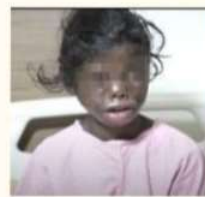

Kids cases - Graphically Visible

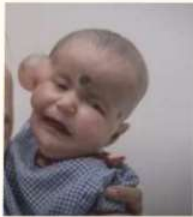

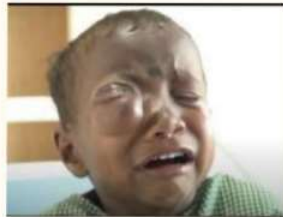

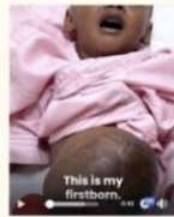

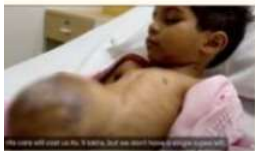

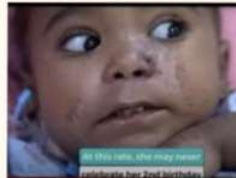

Females - Burn



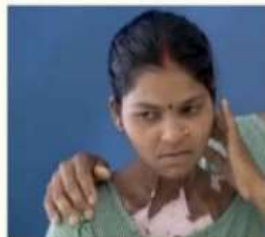

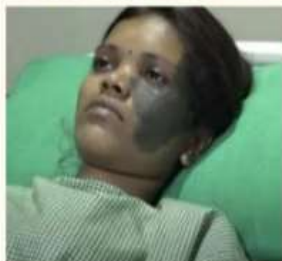

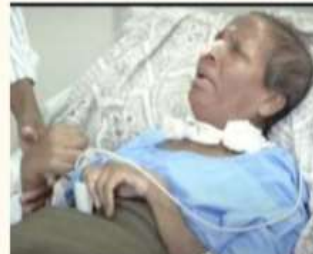

Cystic hygroma-

Lymphangioma



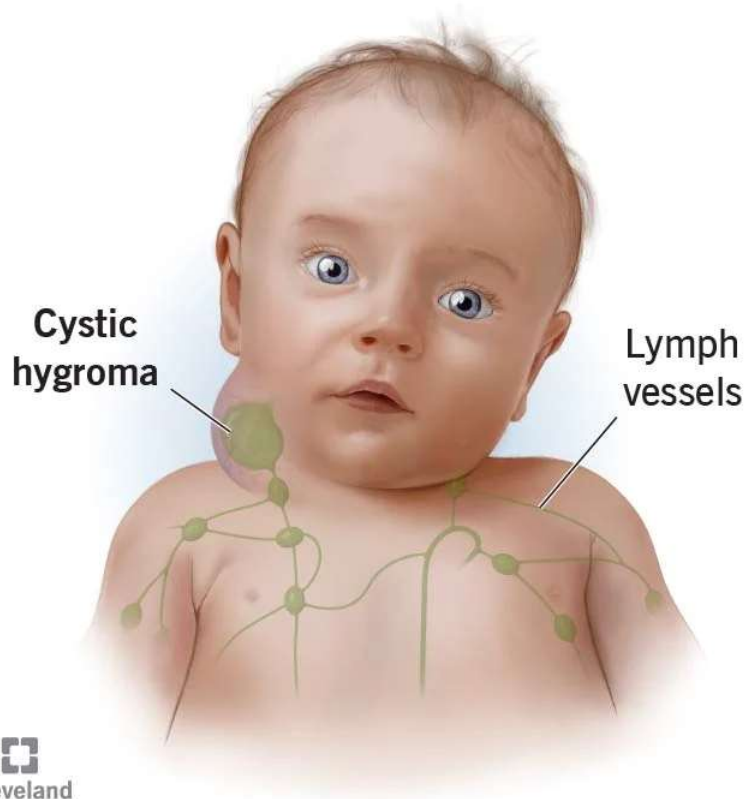

Meningomyoceles

Spina Bifida (Open Defect)



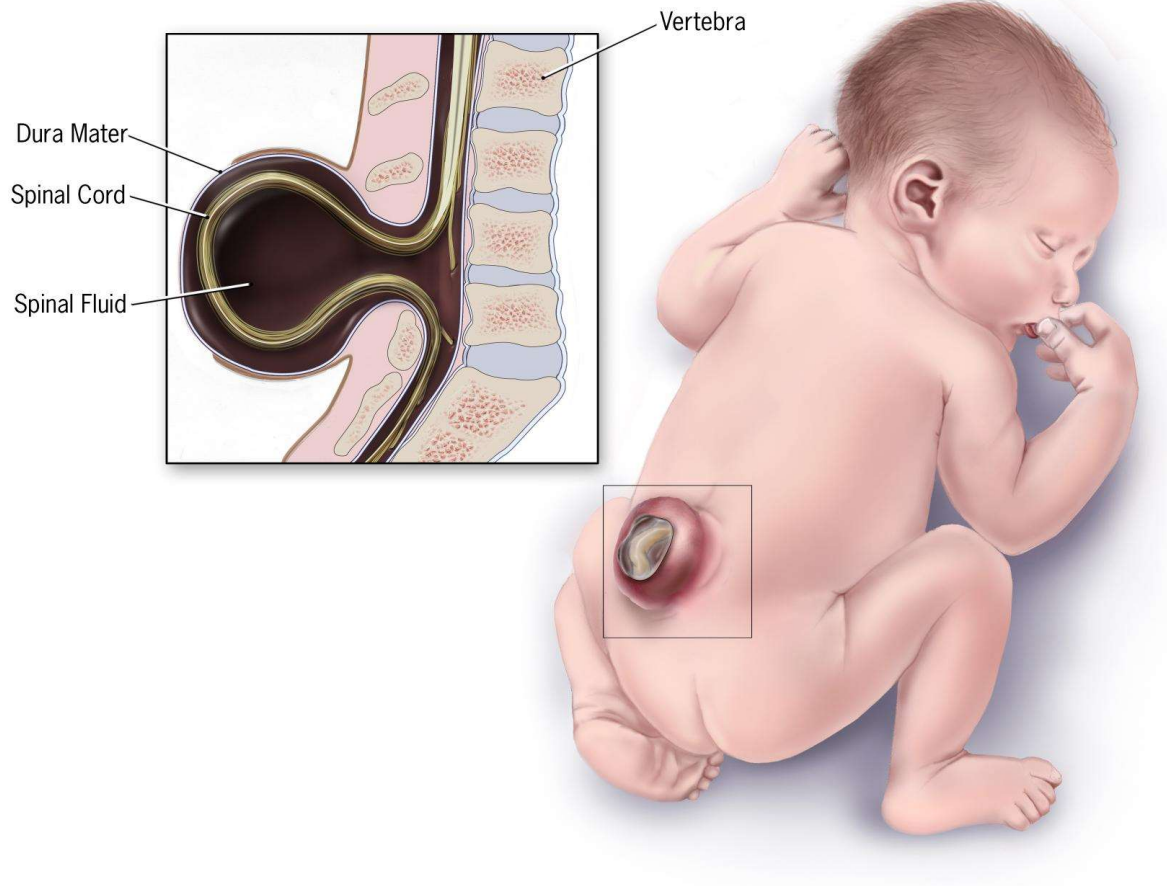

.Huge abdominal tumor-

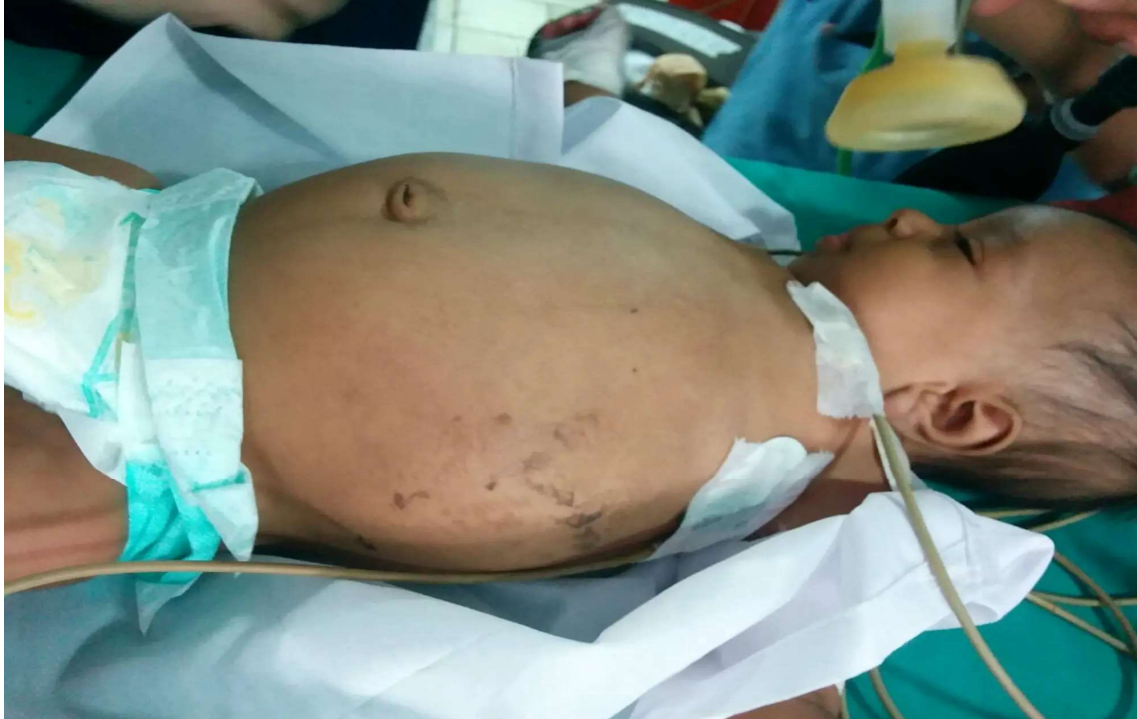

Achalasia



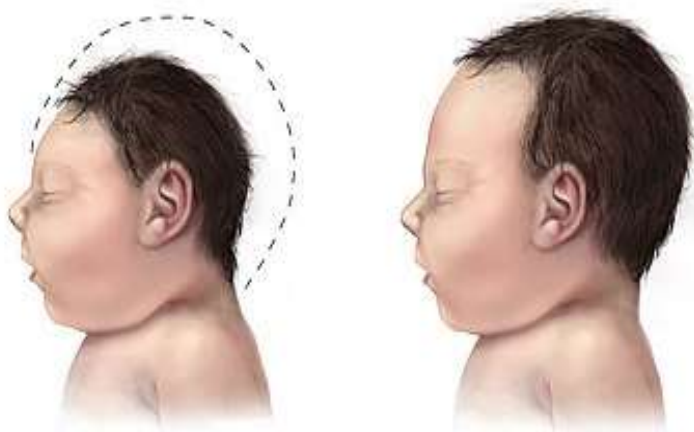

Conjoined Twins

Conjoined Twins (thoracopagus shown here)



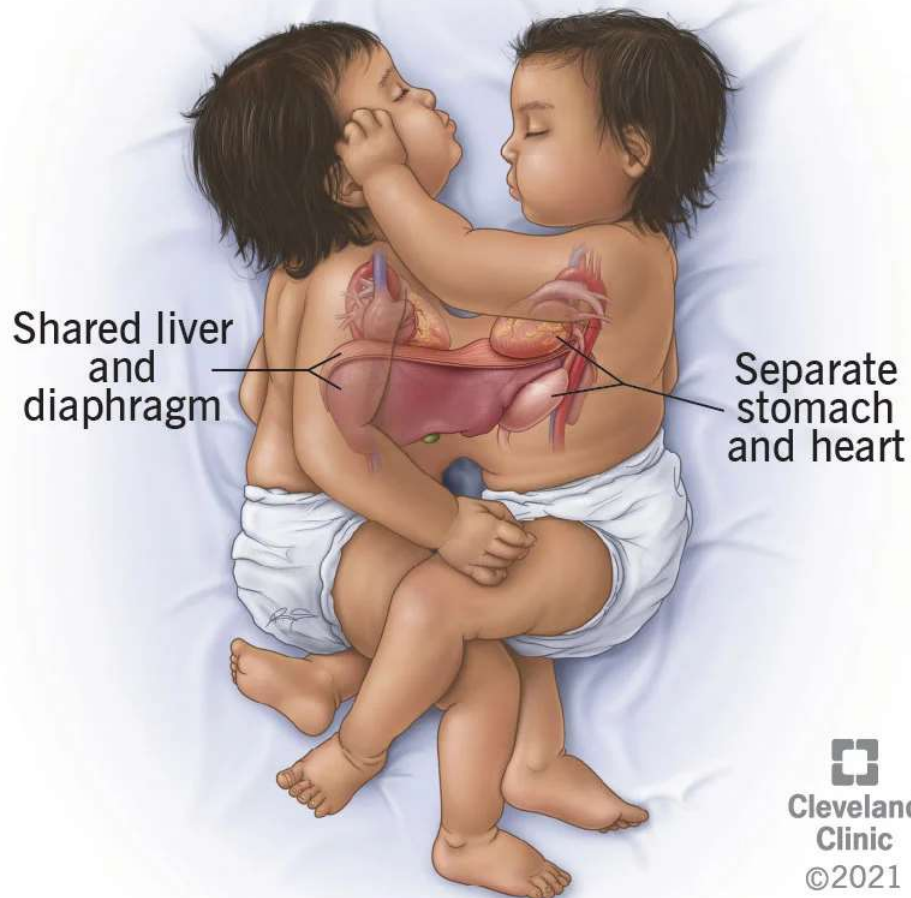

Neck Abnormalities



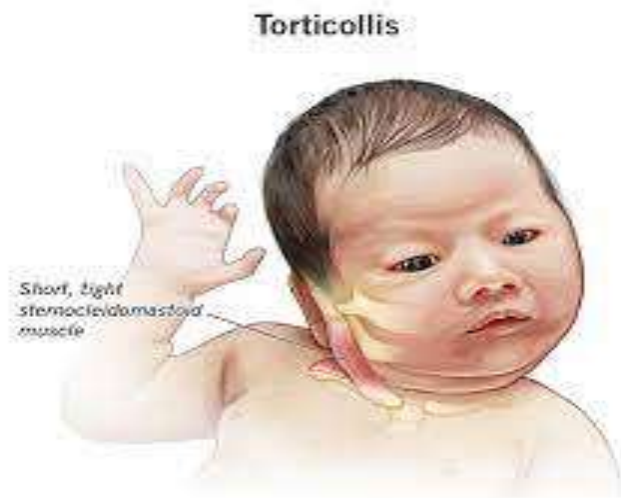

Neuroblastoma



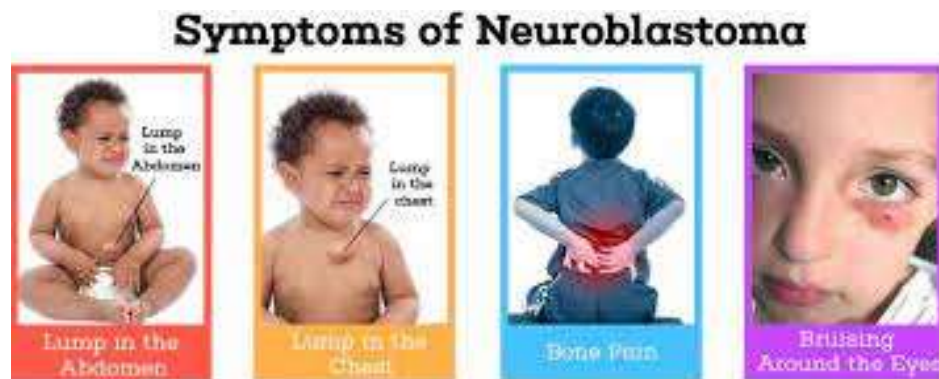

Neuroectoderma tumor



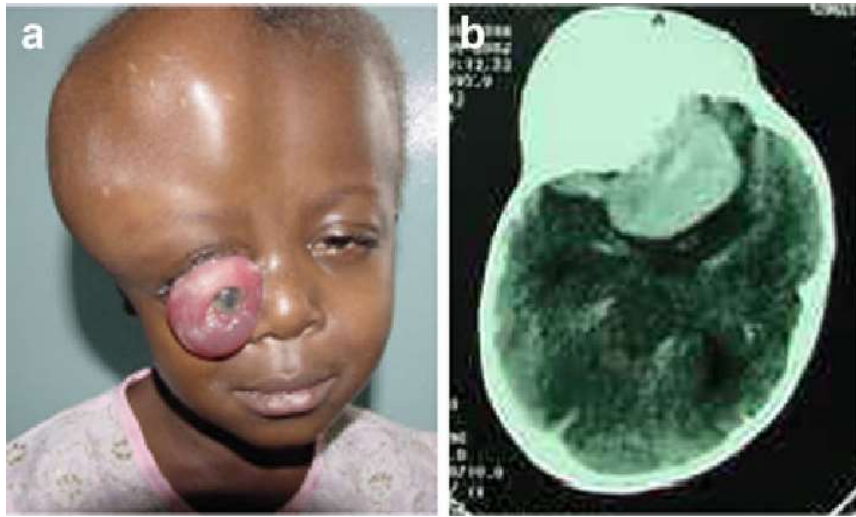

Von Recklinghausen's Disease (Neurofibromatosis 1)



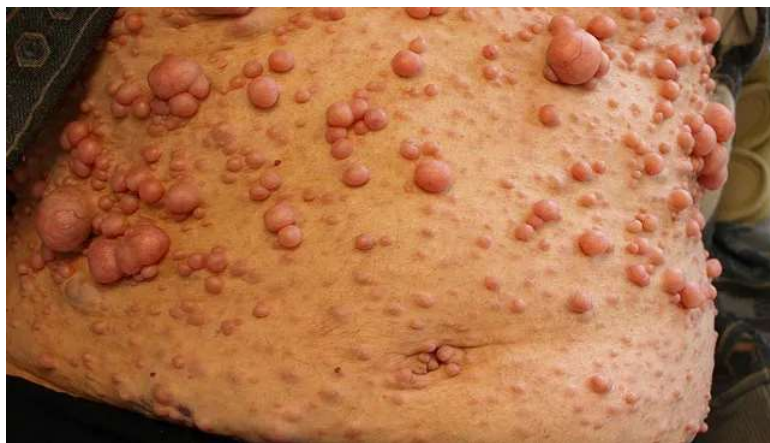

Omphalocele

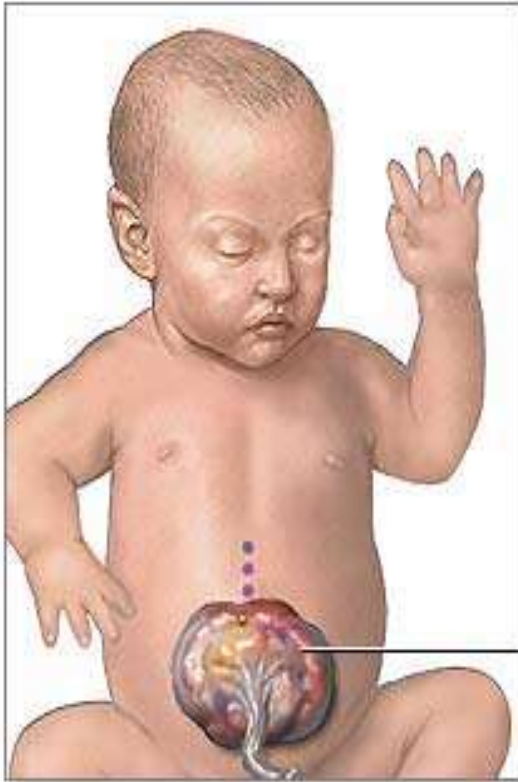

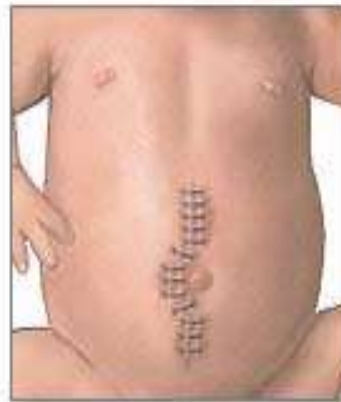

Organs are inspected
for damage and
incision is closed

Defect enlarged
with incision

Bladder exstrophy (EK-stroh-fee)

Male infant with bladder exstrophy



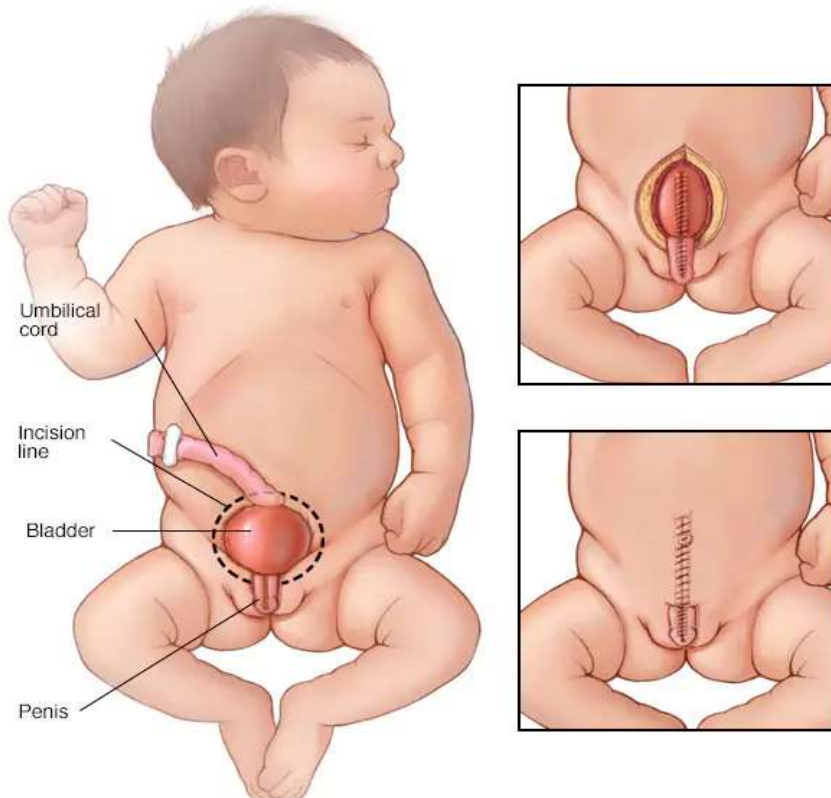

© MAYO FOUNDATION FOR MEDICAL EDUCATION AND RESEARCH. ALL RIGHTS RESERVED.

Ectopia cordis



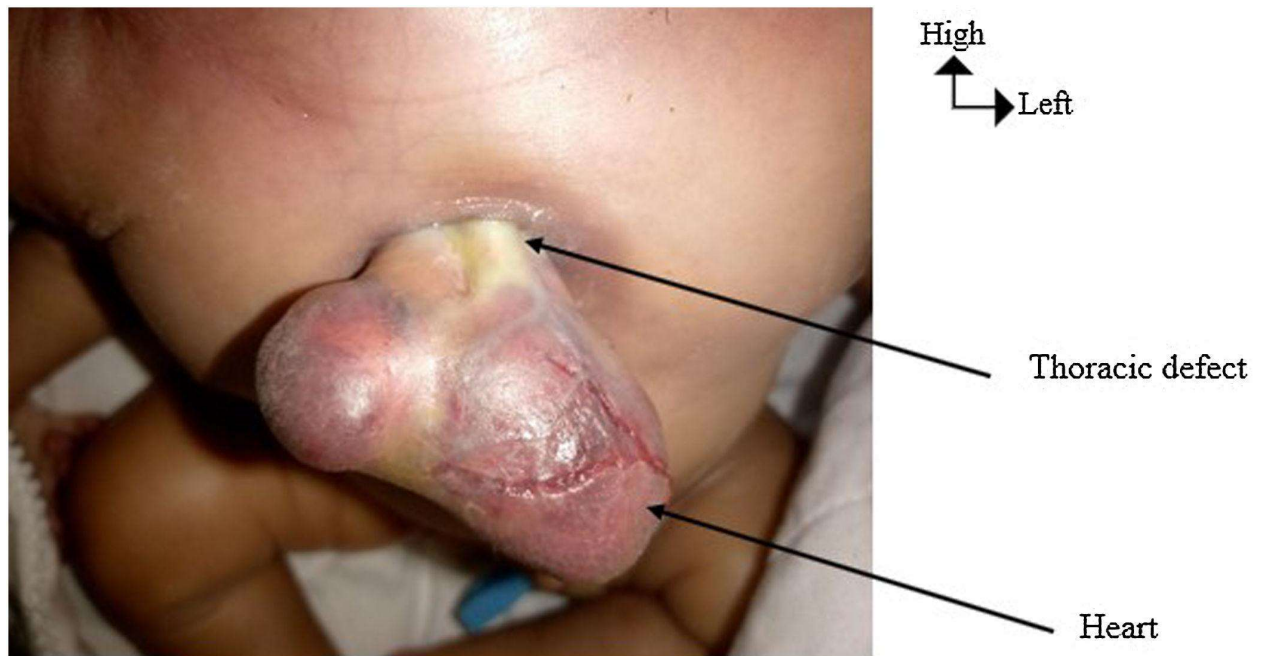

Encephalocele

Q01.0 Frontal



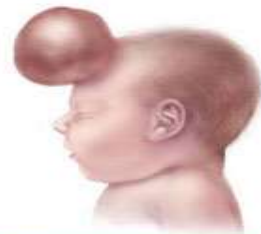

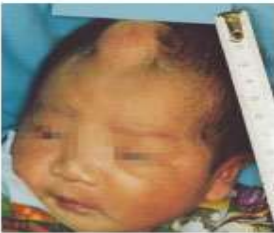

Q01.1 Nasofrontal



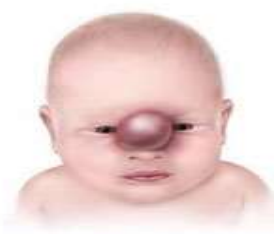

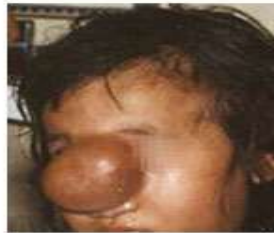

Q01.2 Occipital



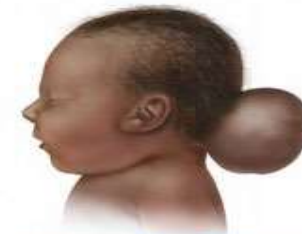

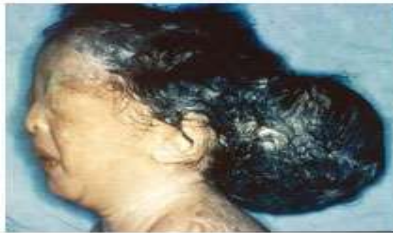

Q01.80 Parietal



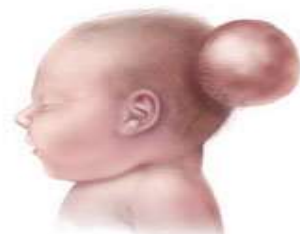

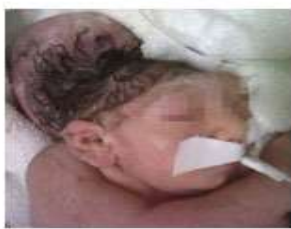

Q01.81 Orbital



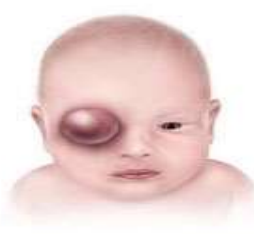

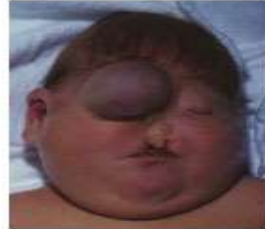

Q01.82 Nasal



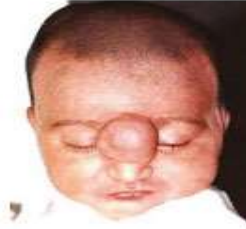

VISIBLE ONCOLOGY CASES



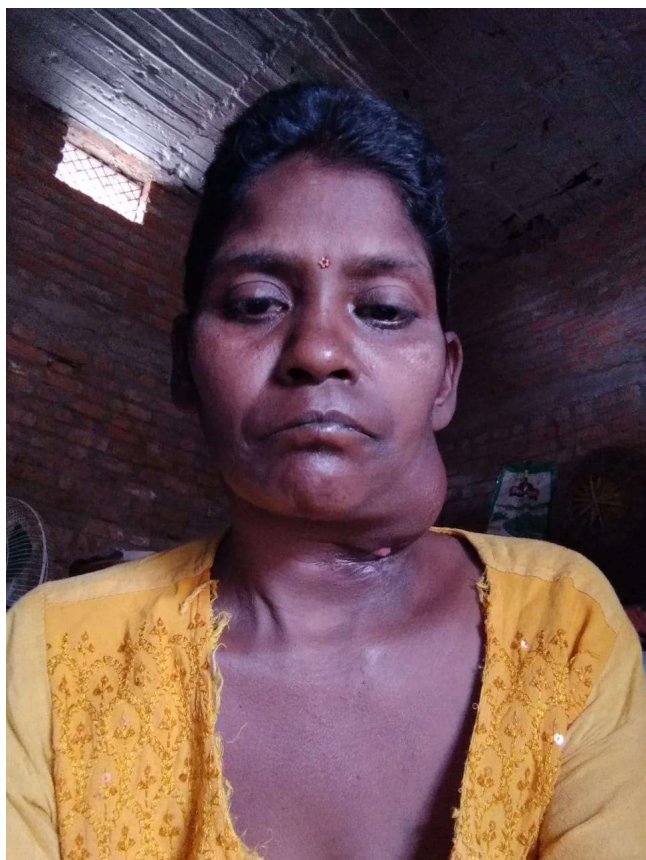

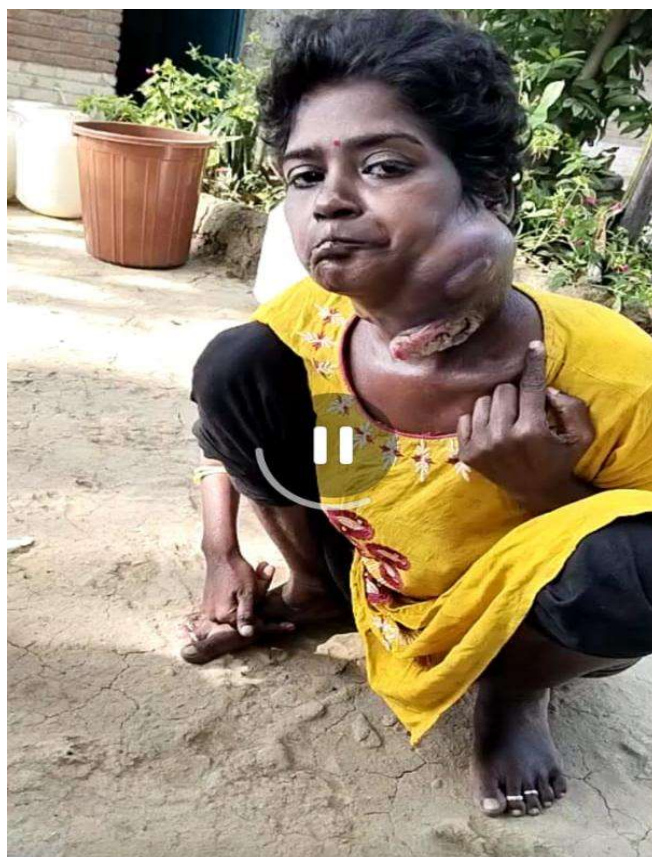

VISIBLE TUMORS



LIP PALLET / LIP CLEFT



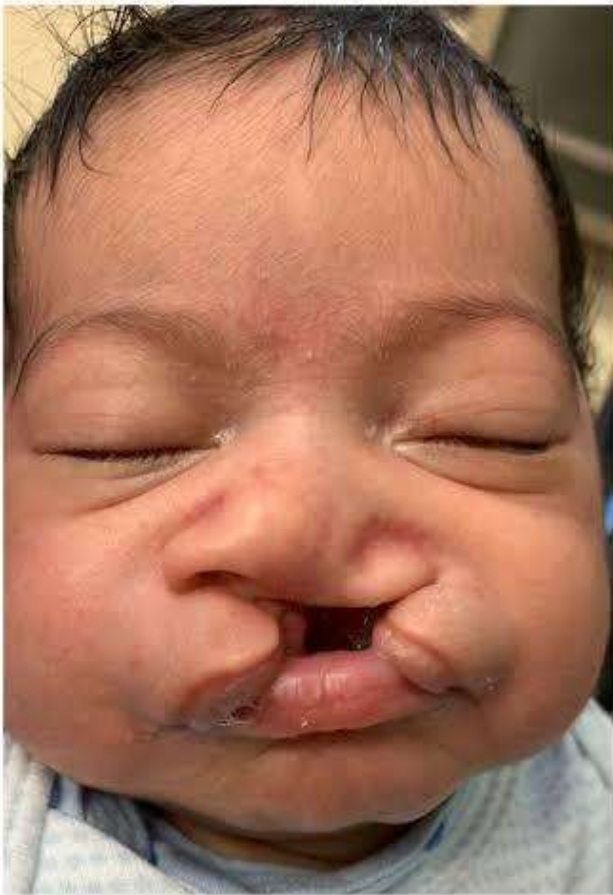

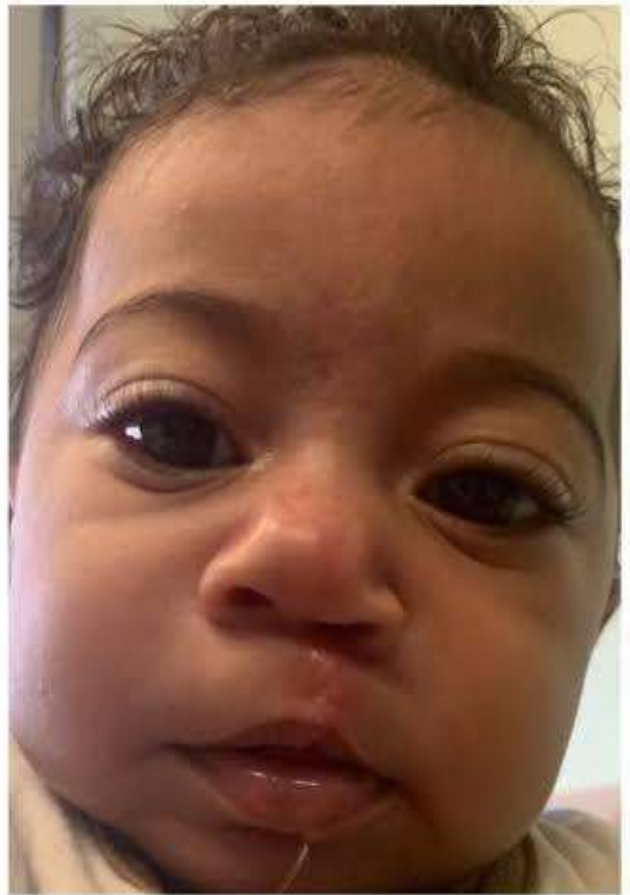

HYDROCEPHALLUS

